

Dialysis access Intervention

GPS cath® High Pressure Balloon

Dr. Kieran Mc Bride

Consultant Interventional Radiologist

Victoria Hospital Kirkcaldy

NHS Fife, Scotland

High Pressure fistuloplasty



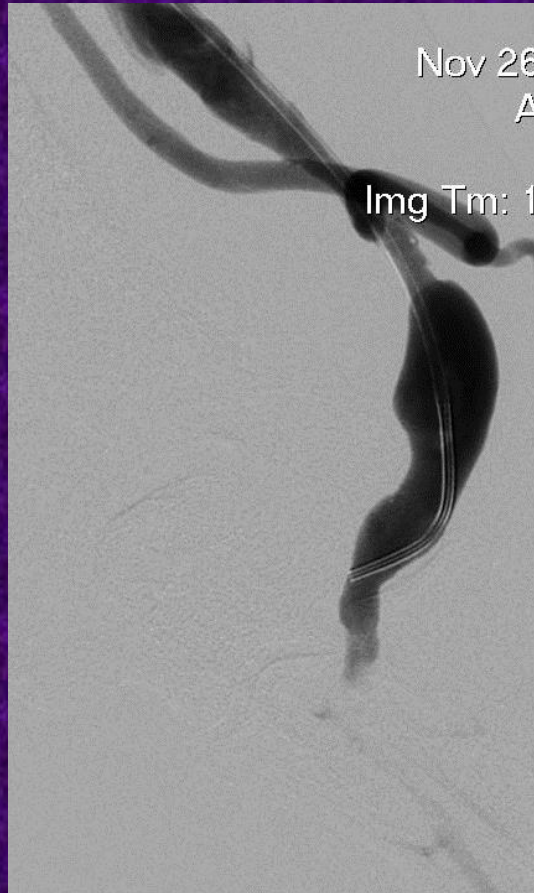

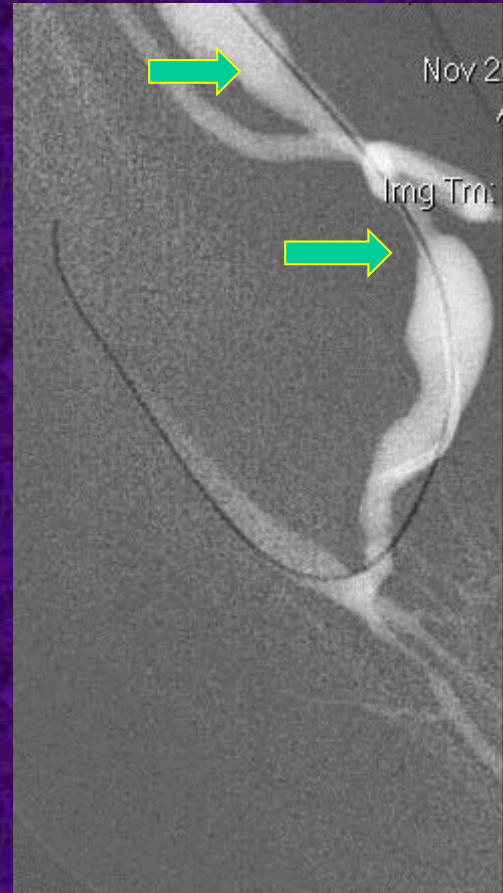

52 yr female
Hemodialysis
Left above elbow
Brachio-cephalic AVF
Autologous vein

Difficult puncture
Prolonged bleeding

VENOUS STENOSIS

High Pressure GPScath



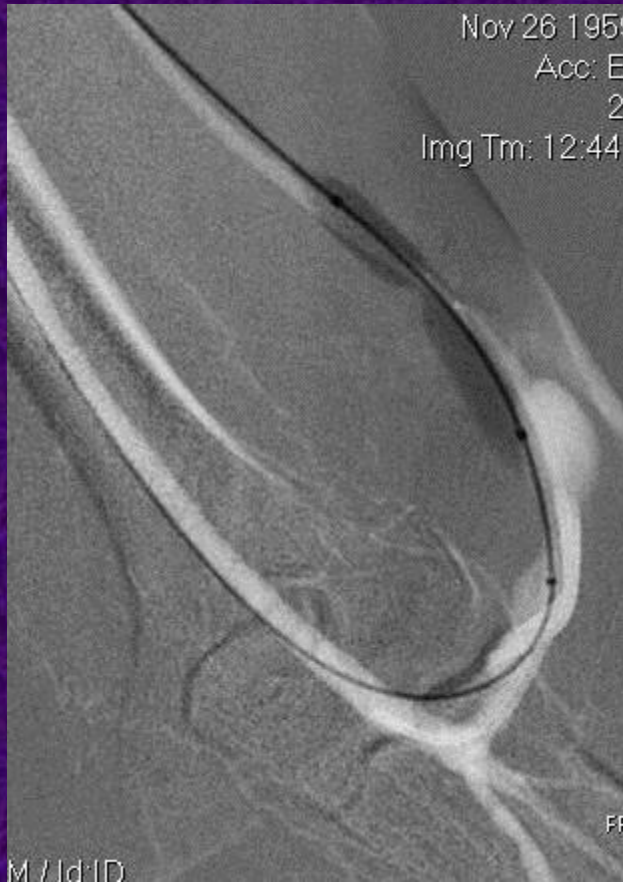

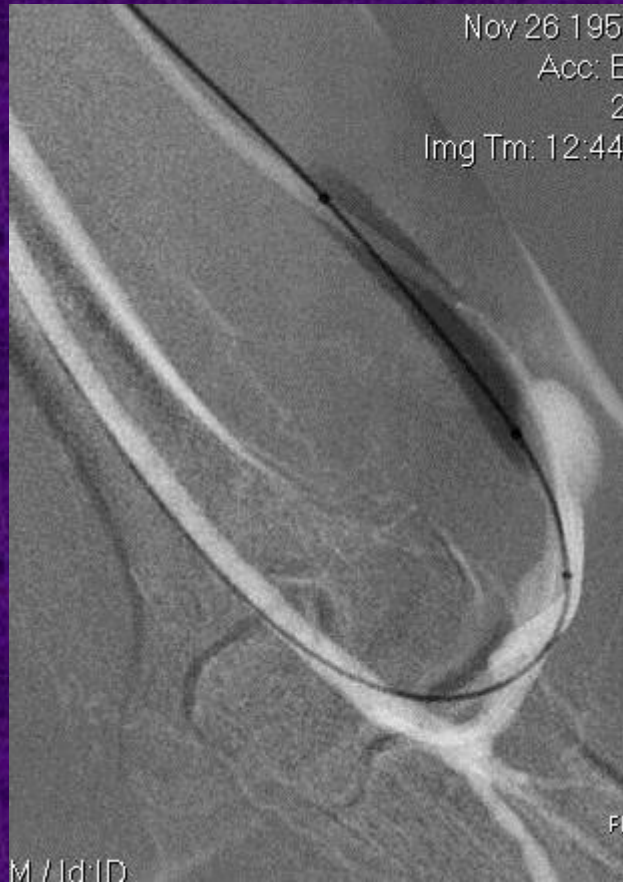

GPS cath
Arrow Teleflex

7 Fr sheath
7 mm X 4cm
25 atmospheres

High Pressure 7mm



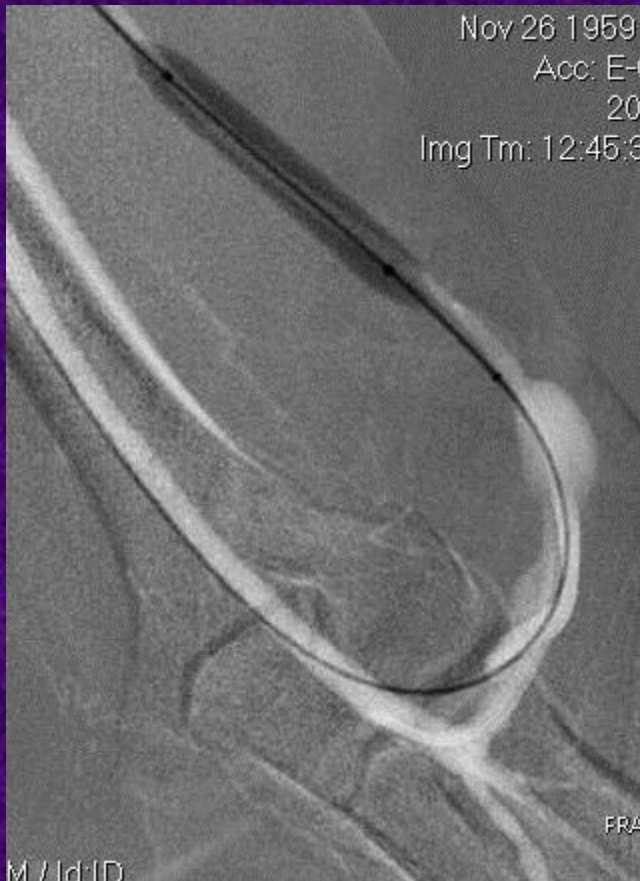

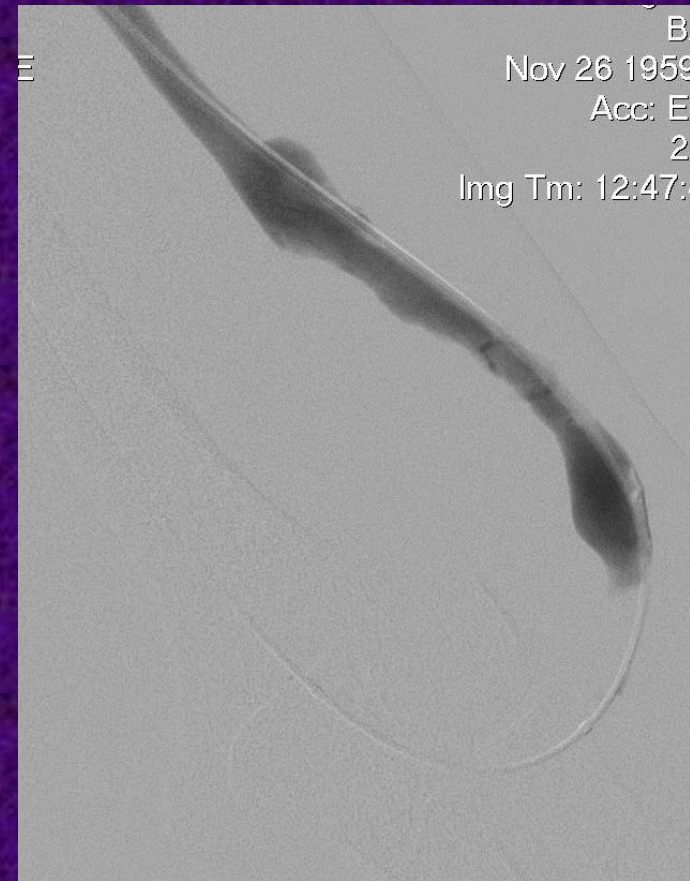

Residual stenosis

Angio performed via GPS

High Pressure 8mm repeat



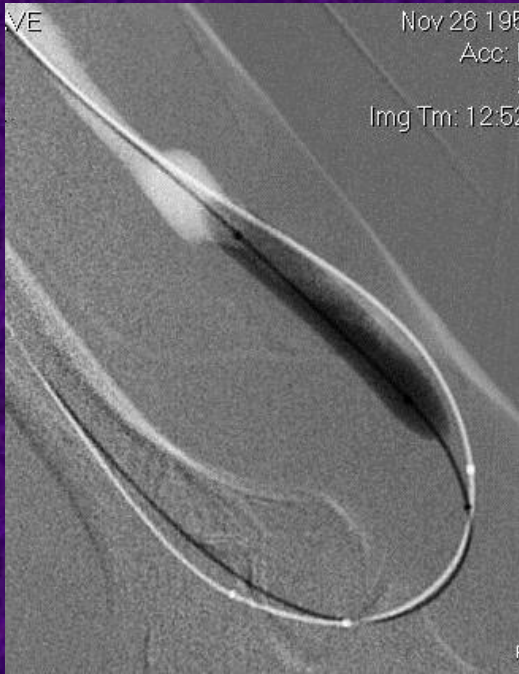

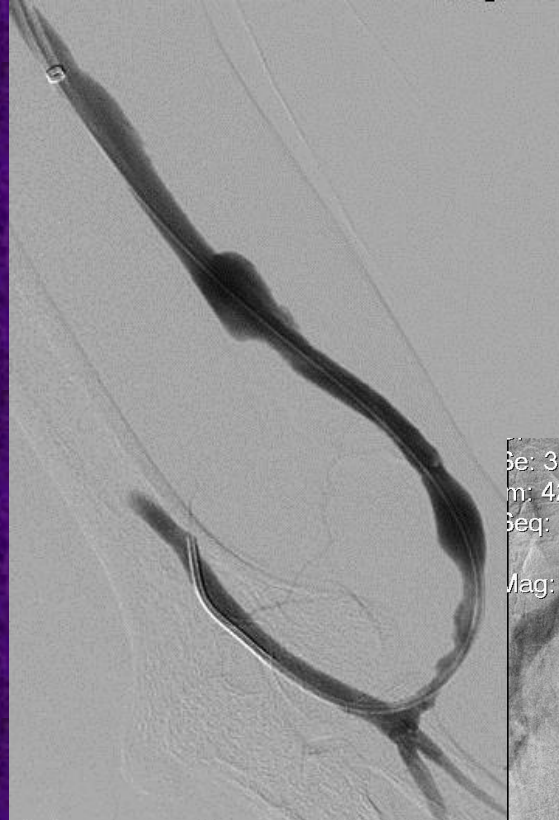

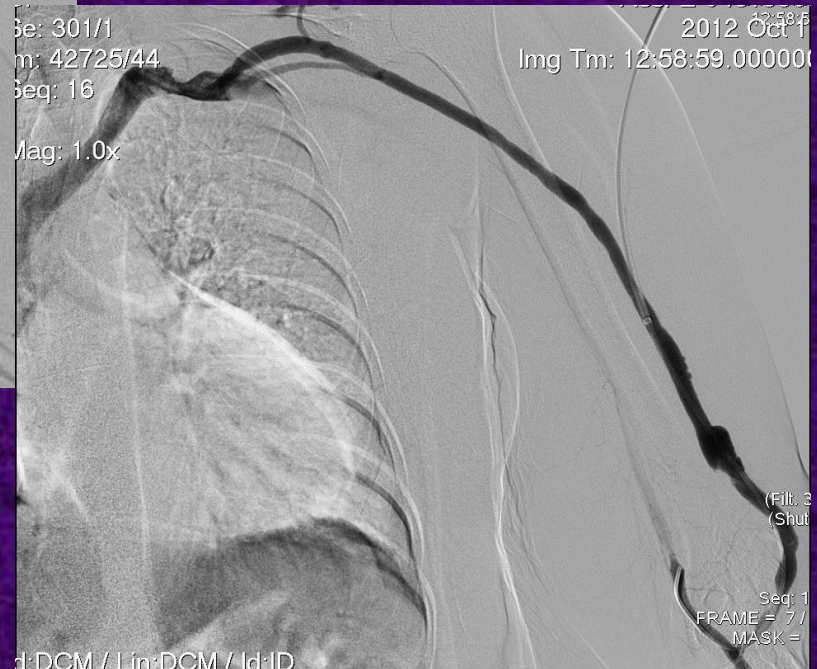

GPS cath 8mm ;
25 atmos